

Claudia Senesac, PT, Ph.D., PCS, is a Clinical Assistant Professor in the Department of Physical Therapy at the University of Florida. She has over 29 years of pediatric clinical experience. She is the owner and administrator of a pediatric physical therapy private practice since 1984 and is a board certified clinical specialist in Pediatrics. Her master's degree is in health science with a focus on motor control. She graduated with a PhD in Rehabilitation Science in 2006 with her research interest focused on motor learning and motor control in the neurologically impaired populations. Dr Senesac has 29 years of extensive cadaver dissection experience at the University of Florida and teaches Functional Anatomy with emphasis on regional dissection and functional structural relationships in the entry-level Doctorate of Physical Therapy program. She is a consultant in advanced joint dissection in the sports medicine and orthopaedic physical therapy residency programs.



Mark Bishop, Ph.D., PT, is an Assistant Professor in the Department of Physical Therapy at the University of Florida. Dr. Bishop received his entry-level training working in Australia and has extensive experience working as a physical therapist. Dr. Bishop teaches functional anatomy in the musculoskeletal track in the entry-level physical therapy program and advanced joint dissection in the sports medicine and orthopaedic physical therapy residency programs.



Table of Contents



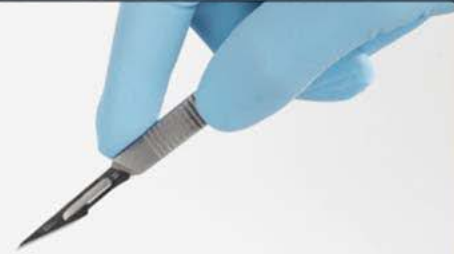

Foreword	v
Preface	vii
Introduction	ix
Dedication	xvii
CHAPTER 1 Superficial Back and Posterior Axilla	1
CHAPTER 2 Pectoral Region	7
CHAPTER 3 Brachial Plexus	10
CHAPTER 4 Anterior Surface of the Arm	13
CHAPTER 5 Flexor Surface of the Forearm	16
CHAPTER 6 Flexor Surface of the Hand	22
CHAPTER 7 Posterior Surface of the Arm	28
CHAPTER 8 Posterior–Lateral Surface of the Forearm	29
CHAPTER 9 Dorsum of the Hand	32
CHAPTER 10 Review of the Upper Limb	34

Table of Contents



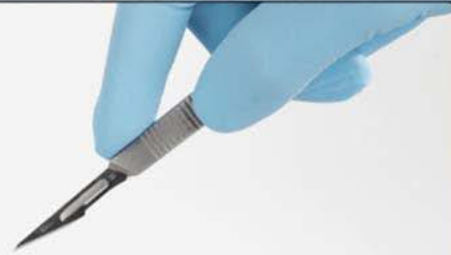

CHAPTER 11 Joints of the Upper Limb	35
CHAPTER 12 Anterior Abdominal Wall	41
CHAPTER 13 Deep Back and Posterior Neck	49
CHAPTER 14 Suboccipital Region	53
CHAPTER 15 Laminectomy—The Spinal Cord	56
CHAPTER 16 The Lumbar Plexus	58
CHAPTER 17 Anterior Thigh—Adductor Thigh	61
CHAPTER 18 Posterior Hip	68
CHAPTER 19 Posterior Thigh	72
CHAPTER 20 Anterior Leg—Lateral Leg	75
CHAPTER 21 Dorsum of the Foot	77
CHAPTER 22 Posterior Leg and Popliteal Fossa	80
CHAPTER 23 The Sole	83
CHAPTER 24 Review of the Lower Limb	86

Table of Contents



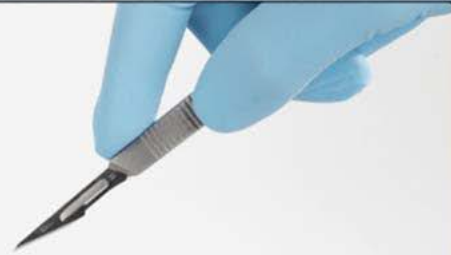

CHAPTER 25 Joints of the Lower Limb	87
CHAPTER 26 The Cranium	93
CHAPTER 27 The Orbit	95
CHAPTER 28 The Face	97
CHAPTER 29 Temporomandibular Joint	101
CHAPTER 30 Lateral Neck	104
CHAPTER 31 Anterior Neck	108
CHAPTER 32 The Larynx	112
CHAPTER 33 Autonomic Nervous System	114
CHAPTER 34 The Thorax—The Lungs	116
CHAPTER 35 The Thorax—The Heart	120
CHAPTER 36 Abdominal Contents	128
CHAPTER 37 Pelvis and Perineum—Male	140
CHAPTER 38 Pelvis and Perineum—Female	145
Index	149